# MECTRON BONE EXPANDERS DR. SENTINERI'S TECHNIQUE

mectron s.p.a., via Loreto 15/A, 16042 Carasco (Ge), Italia, tel +39 0185 35361, fax +39 0185 351374, www.mectron.com, mectron@mectron.com



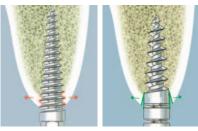

Conventional expander

mectron expander

- → The coronal part of the expander is smooth, only the initial part being threaded. When the smooth part comes into contact with the corticalis, instead of penetrating into it, it displaces it, facilitating lateral expansion.
- → Uses an implantology micromotor for ridge expansion. Maximum control of the direction of insertion and of the torque (screwing power).
- → Use of the ratchet in the last stage of insertion of the expanders. It is possible to make a half or quarter turn at a time.

MONT STATES

## **INICAL CASES**

#### **EXPANSION OF AN ATROPHIC ALVEOLAR RIDGE**

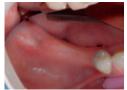

Initial stage

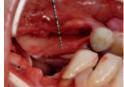

2-mm thick ridge

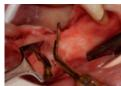

Initial osteoplasty (insert OP3) to increase the thickness of the ridge from 2 to 3 mm

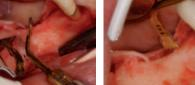

Crestal osteotomy with 0.35 mm thick OT7S-4 insert

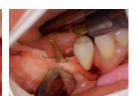

Crestal osteotomy with 0.35 mm thick OT7S-4 insert

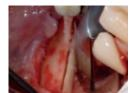

Crestal osteotomy: maximum precision and minimum bone loss

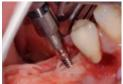

Introduction of 2.5 mm and 3.5 mm bone expanders in sequence

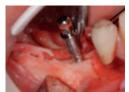

Introduction of 2.5 mm and 3.5 mm bone expanders in sequence

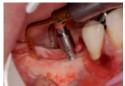

Introduction of 2.5 mm and 3.5 mm bone expanders in sequence

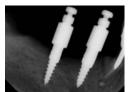

X-ray of bone expanders

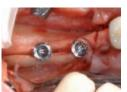

End result

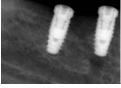

X-ray of end result

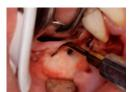

.....

The surgical gap between the two cortical surfaces is filled with a particulate bone graft taken from neighbouring areas with the OP3 insert



#### LATERAL BONE CONDENSATION

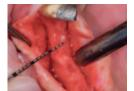

Thickness of the ridge: 3 mm – cancellous bone quality D4

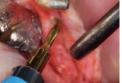

Initial preparation of the site with IM1 insert

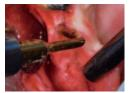

Preparation of the site with IM2P insert

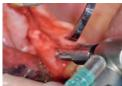

Insertion of an 11.5 x 2.5 bone expander

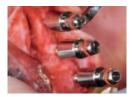

Bone expanders inserted – lateral bone compacting of the medullary bone, with transition from D4 to D3



X-ray view showing expanders in place



Coronal view showing expanders in place

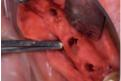

Implant sites after removal of the 11.5 x 2.5 expanders

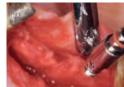

Insertion of 11.5 x 3.5 bone expanders

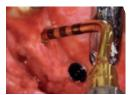

Palatal corticalis preparation (differential implant site preparation)

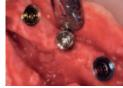

Implants in place (minor vestibular fracture in way of the central implant)



Particulate bone graft

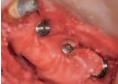

Covering with resorbable membrane

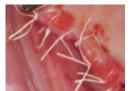

Final suture

### ALTERNATIVE TECHNIQUE TO MAXILLARY SINUS ELEVATION

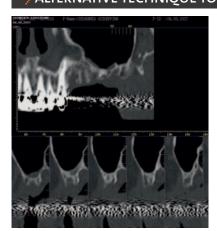

Initial CAT scan – if the implant is placed in an angled position at tooth 26, the maxillary sinus lift technique with lateral approach is not necessary

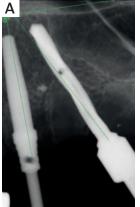

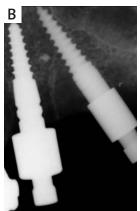

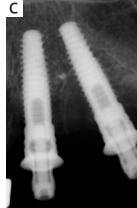

- A) With X-ray guidance, pass anterior to the mesial wall of the sinus using insert IM1 (it is possible to correct the inclination) or a 1-mm bur
- B) Insertion of the 2.5 and 3.5 mm bone expanders, in sequence, with simultaneous lateral bone condensing lateral displacement of the mesial wall of the sinus
- c) Placing the implants

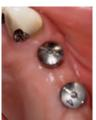

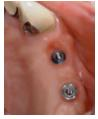

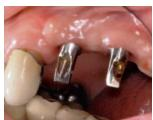

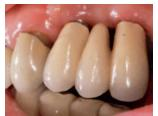

End result

## **MECTRON BONE EXPANDERS**

--- DR. SENTINERI'S TECHNIQUE





